Miscellaneous.

kiss, yet not one in a hundred knows how to extract bliss from levely lips any line Mr. Inches' building, corner of Queen and York Streets, recently occupied by the late Thos. Hatheway & Son. Having enlarged, renovated Public NOTICE is hereby given that all the Customs duties whether specific or ad valorem to kiss. Don't make a mistake, although may favor me with their patronage. of her forehead, on the end of her nose, I import my goods direct from the best manushould have a clean face, a kind eye, and mouth full of expression. Don't kiss everybody. Don't sit down to it; stand up. You need not be anxious about getting in a crowd. Two persons are plenty to corner and catch a kiss; more than two spoil the sport. Take the left hand of the lady in your right; let your hat go-any place out of the way; throw the left hand gently over the shoulder of the lady and let it fall down the right side toward the belt. Don't be in a hurry; draw her gently, lovingly to your heart. Her hand will fall lightly upon your shoulder-and a handsome shoulder strap it makes! Don't be in a hurry. Send a little life down your left arm. Her left hand is in your right, let there be an impression to that, not like the grip thought and respect. Don't be in a hurry. Her head lies carelessly on your shoulder. You are nearly heart to heart -look down into her half closed eyes. Gently, though manfully press her to To William Gillespie, David Gillespie, Robert your bosom. Stand firm. Be brave, but don't be in a hurry. Her lips are almost open. Lean lightly forward with your head, not the body. Take good aim. The lips meet—the eve closes—the heart opens—the soul rides the storms, troubles and sorrows (don't be in a hurry)—heaven opens before you—the world shoots un
| May, A.D. 1857, and made between James Gillespie, aforesaid, of the one part, and Benjamin P. Griffith, of said Woodstock, of the other part, der you feet as a meteor flashes across Registered in Carleton County Record in Book altar of love as zephyrs dance with the dew-trimmed flowers—the heart forgets Its bitterness, and the art of kissing is learned. No fuss, no noise, no fluttering and squirming like the hook-impaled worms. Kissing don't hurt; it don't require a brass band to make it legal.

The Pole Kat.—Mi friend did u ever examine the fragrant pole kat klussely?

I guess not they are a kritter who

I guess not, they are a kritter who won't bear examining with a microskope.

They are butiful beings, but oh! how desceptive.

They are butiful beings, but oh! how desceptive.

One Andrew Kerr, with the buildings and improvements thereon—and which was conveyed by said Benjamin P. Griffith to the late John Caldwell, by deed of assignment made 26th June, A.

D. 1858, Registered in said Carleton County Record in Book T, on pages 583 and 584. Dated desceptive.

Their habits are phew, but unique. They are called pole kats bekause it is not convenient tew kill them with a klub Executrix and Assignee of Heirs of late John but with a pole, and the longer the pole the more konvenient.

about the rite length ov the pole tew be used, but i wood suggest that the pole be 1872. Summer Arrangement. 1872 about 365 feet, espeshily if the wind is in

favor ov the pole kat. she or it doz, is to embalm the air for necting with night trains for Boston. menny miles in diameter with an akri-menious cilfacktory refreshment which significant will leave Carleton for Fredericton,

the day may kum when it will be bottled up like musk, and sold fur 871 cents per and Fredericton. bottle; bottles small at that.

One pole kat in a township is enuff, especially if the wind changes semi-oc-A pole kat's skin iz wuth 2 dollars in

market, after it is skinned, but it iz wuth \$3 and fifty cents tew skin it. This iz one wun way tew make 12 1872. Summer Arrangement. 1872 shillings in a wet day. - Josh Billings.

A BEAUTIFUL FIGURE.—Life is like a fountain fed by a thousand streams that perisoes if one be broken. Thoughtless mortals are surrounded by innumerable at 7, a.m.

No. 4 will leave St. John for Point DuChene dangers which makes it so much more at 11.10 a. m. strange that they escape so long than that they almost all perish suddenly at No. 8 will leave St. John for Sussex at 5 p.m. last. We are encompassed with accidents every day sufficient to crush the de- a m. of disease are planted in our constitution by nature. The earth and the atmosphere whence we draw the breath of life are impregnated with death; health is made to operate to its own destruction. The food that nourishes contains the elements of decay; the soul that animates it by vivifying, first tends to wear.

Of disease are planted in our constitution by nature. The earth and the atmosphere whence we draw the breath of life are impregnated with death; health is made to operate to its own destruction. The food that nourishes contains the elements of decay; the soul that animates it by vivifying, first tends to wear.

Of disease are planted in our constitution of the "Kirk Meal; Beans, Hams; Washing Crystal, Cold Water Soap, Tobacco, Cigars, Soda, Dried Apples, Green Apples—to sell by bushel; Rope, Knives, Eorks, Spoons; Bathing Tubs, Palis, Raisins, Dulce, Cheese, Ginger, Pepper, Cream Tartar; Fresh Ground Coffee constantly on hand; Starch, Mustard, Nutmegs, Prepared Corn. No. 7 will leave Pt. DuChene for St. John at 10 40 a. m.

No. 7 will leave Pt. DuChene for St. John at 10 40 a. m.

No. 9 will leave Pt. DuChene for St. John at 10 40 a. m.

No. 9 will leave Pt. DuChene for St. John at 10 40 a. m.

No. 9 will leave Pt. DuChene for St. John at 10 40 a. m.

No. 9 will leave Pt. DuChene for St. John at 10 40 a. m.

No. 9 will leave Pt. DuChene for St. John at 10 40 a. m.

No. 9 will leave Pt. DuChene for St. John at 10 40 a. m.

No. 9 will leave Pt. DuChene for St. John at 10 40 a. m.

No. 9 will leave Pt. DuChene for St. John at 10 40 a. m.

No. 9 will leave Pt. DuChene for St. John at 10 40 a. m.

No. 9 will leave Pt. DuChene for St. John at 10 40 a. m.

No. 9 will leave Pt. DuChene for St. John at 10 40 a. m.

No. 9 will leave Pt. DuChene for St. John at 10 40 a. m.

No. 9 will leave Pt. DuChene for St. John at 10 40 a. m.

No. 9 will leave Pt. DuChene for St. John at 10 40 a. m.

No. 9 will leave Pt. DuChene for St. John at 10 40 a. m.

No. 9 will leave Pt. DuChene for St. John at 10 40 a. m.

No. 9 will le caying tenements we inhabit. The seeds elements of decay; the soul that animates it by vivifying, first tends to wear it by its own action; death lurks in ambush along the paths. Notwithstanding the truth is so probably confirmed by the the truth is so probably confirmed by the daily example before our eyes, how little a.m. do we lay it to heart! We see our friends and neighbors die, but how sel-

pair started; mounted his horse, over them twenty miles away—seized the woman in an iron grasp, compelling her to put in her false teeth which in her flight had been forgotten, and were brought by him, gave the man a plug of tobacco, and threatened them both with instant death, if they should come back to be supported by him.

St. Wood Reward!

TAKES this opportunity of thanking his friends and the public generally, for the liberal patrongs formerly received, and respectfully informs them that he has remeved to the House and the public generally, for the liberal patrongs formerly received, and respectfully informs them that he has remeved to the House and the public generally, for the liberal patrongs formerly received, and respectfully informs them that he has remeved to the House and the public generally, for the liberal patrongs formerly received, and respectfully informs them that he has remeved to the House and the public generally, for the liberal patrongs formerly received, and respectfully informs them that he has remeved to the House and the public generally, for the liberal patrongs formerly received, and respectfully informs them that he has remeved to the House and the public generally, for the liberal patrongs formerly received, and respectfully informs them that he has remeved to the House and the public generally, for the liberal patrongs formerly received, and respectfully informs them that he has remeved to the House and the public generally, for the liberal patrongs formerly received, and respectfully informs them that he has remeved to the House and the public generally, for the liberal patrongs formerly received, and respectfully informs them that he has remeved to the House and the public generally, for the liberal patrongs formerly received, and respectfully informs them that he has remeved to the House and the public generally, for the liberal patrongs formerly received, and respectfully informs them that he has remeved to the House and the public generally, for the liberal patrongs f The horrible tale of the revenge taken

"Sam, you's learned de law; ean you say if ole Lucifer was to lose his tail, where he would go to find anoder one?' "Why, to the tavern, of course, you ignoramus—dat's de only place I knows "HE subscriber would respectfully intimate that he has purchased the BRIGHTON MILL PROPERTY, formerly owned by W. on, where they re-tail bad spirits."

A country deacon went home one a call. An experience of thirty years in milling evening and complained to his wife that will, he trusts, be a sufficient guarantee of his he had been abused down at the store knowledge of the business. shamefully-one of the neighbors, he said, culled him a liar. Her eyes flashed with indignation. "Why didn't you tell him to prove it?" she exlaimed. "That's the very thing-that's the trouble!" replied the husband; "that's just what I did do: I told him to prove it, and-he did

a street gamin, "may I enquire where Robinson's drug store is?" "Yes, mister.

"Well, where?" rejoined the gentle- per 100 lbs. man, impatiently.

"Don't know," answered the urchin.

right with invincible resolution, who resists the sorest temptations from without, and within, who bears the heaviest nia.

By Steamer from Collingwood or Sarnia to Fort on Wednesday, 29th ult., and will, after discharging Freight. &c., proceed to New burdens, cheerfully, who is calmest in William. storms, and most fearless under menaces, and wan Lake. and whose reliance on truth, virtue and 310 miles broken navigation in open boats, from to Glasgow. Return Tickets can be had at reduced heaven is most unfaltering.

The marriage service, in the opinion of 95 miles by Cart or Waggon from North West a western paper, should be changed to Angle, Lake of the Woods to Fort Garry. read, "Who dares take this woman?"— tents will be provided for the accommodation of Tuesday, 25th June. | Saturday, 29th June. And the groom shall answer, "I dare." Emigrants on the Portages. Passengers, should take their own supplies. Provisions, will, however, For shame!

"It is dangerous to be working with the Woods. a sewing machine, near a window, in a THROUGH TICKETS TO FORT GARRY VIA FORT thunder-storm." Jones says he has found it dangerous to sit near some sew- ern, Great Western, and Grand Trunk Railways. ing machines when there is no thunder-

storm. Filial gratitude is an amiable trait grant.

Anomaly of debts. The more you Dep't of Public Works contract them the less they contract, | Ottowa, 30th May, 1872. 3in.25.

READY

COR the better accommodation of our customers, and to meet the requirements of my in-THE SCIENCE OF KISSING .- People will creasing business, I have leased the large store RE-BONDING AND RE-WAREHOUSING OF more than they know how to make dia- and refitted the same, I am now much better pre- now payable on Tea or Coffee imported into Canamonds from charcoal. And yet it is easy, pared to do business. I have now, including da shall be repealed upon, from and after the 1st the basement, four store-rooms, 20x60 feet, well July next. And notice is further given that Tea at least for us! First know whom you are filled with goods, and can accommodate all who and Coffee in the Original Packages on which such

of her forehead, on the end of her mose, or knock of her waterfall. The gentle
I import my goods direct from the best manufacturers in England and the Unived States, and

Converd.

Collecter of Customs at the Port where they are so the Governor, by an Order in Council, bearfacturers in England and the Unived States, and Converd. man should be a little the tallest. He I have determined that my Stock shall be in General. quality and quantity second to none in this city. New GOODS just received and to arrive by

> 604 Packages of FURNITURE 6 Bales Mattrases and Pillows; 41 Cases and Barrels of Glassware; 32 Crates and Casks China, White Granite and

Earthenware; 2 casks and 3 cases of Silver Plated Ware; 1 case of Combs and Brushware: 2 cases Japanaed and Toilet Ware; 21 Children's Carriages, 1 bundle Carriage 10 cases of Wood, Sheerwood & Co.'s Fancy

Wire Goods: 2 cases of Cutlery; 5 bbls. Britannia and Block Tin Ware; 10 bundles of Toy Carts and Buggies; 3 cases of Toys and Fancy Goods; 1 cask of Chandeliers for Churches, Halls and Dwellings;

In the Hat department will be found 47 dez. of New Stock, personally selected. All the best of a vice, a gentle clasp, full of electricity, styles of the season. D. Magee & Co's spring style of silk Hat. JAS. G. McNALLY. Fredericton, May 21, 1872

> MORTGAGE SALE. Gillespie, Margaret Campbell, and the other

TOTICE is hereby given, that by virtue of a IN power of sale contained in a certain Indenture of Mortgage, dated the Fourteenth day of May, A.D. 1857, and made between James Gilthe evening sky (don't be afraid)—the pose of satisfying the moneys secured by the said Mortgage, default having been made in the payaltar of love as zephyrs dance with the ment thereof, be sold at Public Auction, in front

the 25th day of June, A. D. 1872. For further

particulars apply to
ELIZABETH CALDWELL, Caldwell.

Writers on natural history disagree Western Extension Railway

ON and after Wednesday, 12th inst., until further notice, Trains will run as follows:— When a pole kat iz suddenly walloped Express, with Pullman Cars, will leave St with a very long pole, the fust thing he, John for McAdam Junction at 8.30 a. m., con-Express will leave St . John for Fredericton at

permeates the ethereal flewid with an entirely original smell.

This smell iz less popular in the fashunable wurld than lubins extract,—but the derivation of the extract of the derivation of the extract of the extrac 7.40 a. m., and 2.45 p. m. Freight will leave McAdam at 8 a. m., for St.

Government Railways.

St. John, June 10, 1872

N and after Monday, 20th May, Trains will call.

GOING LAST. No. 2 will leave St. John for Point DuChene No. 6 will leave St. John for Petitcodiac at 2.30

No. 12 will leave Jansec for Amherst at 11.44 No. 14 will leave Painsec for Amherst at 6.45

No. 11 will leave Amherst for Pansec at 6.30

Moncton at 7 a.m. Nos. 2, 8, 12, 1, 5, 9 and 11 will be Passenger dom does it occur to our thoughts that our knell may next give the warning to will be Freight Trains, with Passenger Car attached. Nos. 6, 14, 3 and 13 will be exclusively LEWIS CARVELL,

General Superintendent.

Grist Mill!

T. BAIRD, where he will be found ready to wait upon customers, and will spare no pains in giving satisfaction to all who may favor him with

Woodstock, May 21, 1872-tf-21



"Boy," said a hurrying pedestrian to A FTER the 25th of June next, emigrants will be sent to Fort Garry at the following rates: Bolivia, TORONTO TO FORT WILLIAM. Adults, \$5; Children under 12 years \$2 50, 150 lbs. personal baggage free. Extra luggage, 35 cents | Castalia

FORT WILLIAM TO FORT GARRY. Emigrants, \$15; Children under 12 years \$8; 150 | Assyria, lbs. personal baggage free. Extra luggage, \$2 per Anglia, The great man is he who chooses the loss (No horses, oxen, waggons, or heavy farming implements can be taken.)

Anglia, Australia, Britannia,

THE MODE OF CONVEYANCE. By railroad from Toronto to Collingwood or Sar-

45 miles by waggon from Fort William to Sheb-Shebandowan Lake to the North West Angle of rates. the Lake of the Woods. Between Fort William and Fort Garry, huts and be turnished at cost price at Shebandowan Lake, Fort Frances, and the North West Angle, Lake of Halifax or St. John, on through bills lading.

Can be had at Toronto, at the stations of the North-Emigrants are requested to take notice that packages are limited to 150 lbs. weight for convenience of transport on the portages, and that baggage and

by every means, and will meet its appro- sport of heavy articles. F. BRAUN,

PUBLIC NOTICE. CUSTOMS DEPARTMENT,

Ottawa, 10th June, 1872. duties have been paid may be re-bonded and re-Being centrally located, directly opposite the warehoused at any time before the 29th day of a mistake may be good. Don't jump up market and steam ferry, near several of the June, in the present year, and that on their being like a trout for a fly, and smack a woman principal Hotels and Railway Station, persons so re-bonded and re-warehoused the amount of the on the neck, on the ear, or on the corner from the country will find it the most convenient specific duties paid on such Tea and Coffee, shall be repaid to the owner thereof and a drawback by the

> R. S. M. BOUCHETTE. Commissioner of Customs. CUSTOMS DEPARTMENT,) OTTAWA, June 11th, 1872. (RE-WAREHOUSE OF TEA AND COFFEE. **D**UBLIC NOTICE is hereby given that parties Lentitled to re-bond and re-warehouse Tea and Coffee under the recent Resolution of the House of Commons notice of which apppears in the extra of the Canada Gazette of this date, may so re-bond and re-warehouse such Tea and Coffee at the nearest Port at which the same may be, or such Tea and Coffee may be deposited and re-warehoused in

any Inland Revenue Warehouse should such Inland Revenue Warehouse, be at or nearest to the place where such Tea or Coffee may be, the Collector or Officer of Inland Revenue having charge of such Warehouse, in a place where no Customs Warehouse exists, being instructed to recover such Tea and Coffee in the manner and under the conditions in the said notice mentioned. R. S. M. BOUCHETTE, Commissioner of Customs.

MILLER BROS., CUTLER & Co. GENERAL COMMISSION MERCHANTS

Lumber, Flour, Grain. &c., No. 225 STATE STREET, BOSTON. Heirs of James Gillespie, late of the Parish of GEO. W. MILLER. NATHL. E. CUTLER Woodstock, deceased, and all others whom if CHAS. R. MILLER. DAVID C. CUTLER. A. G. INGRAHAM, Agent, Fredericton

> Advances made on Consignments. -16 STONE STORE

VICTORIA CORNER.

BOOTS AND SHOES Glassware, Patent Medicines; Ladies' Hats and Trimmings:

New School Books: Pens, Inks, &c. &c.; Also a large assortment of Men's and Boys' Clothing, Hats, &c. COBURGS, REPPS, &c.

Please call before purchasing elsewhere. Victoria Corner, May 15, 1872.

NEW GOODS. At GALLAGHER'S!

THE subscriber would respectfully inform the public that he has added to his former stock a new and carefully selected sssortment of Dry Goods and Groceries. Consisting of Cottons. Coburgs, French Merinoes, Alpaceas, Lustres, Prints, Brilliants and Dimitys, Shawls, Ladies' Sacques, Linen Goods in variety, Table Cloths, Towels and Napkins, Laces, Rib-

bons, etc., in endless variety.

Our stock of Groceries consists of Teas, Sugars

—Brown and Refined; Molasses, Tobaccos, Rice,
Raisins, Biscuit, Apples—Dried and otherwise,

Coarse and Fine Salt, Grockery, Glasses, Gat Coarse and Fine Salt, Crockery, Glassware, Cut lery, etc.; Kerosene of a superior quality.

We will certainly sell at the lowest possible prices. We return to the public our thanks for past patronage, and hope by increased facilities and the most unremitting attention to the wants of customers to retain a continuance of the same, Cottons, Flannels, Choice Prints, Boys' Tweed and will be happy to exhibit our Goods to all those who have not hitherto favored us with

Cash or Country Produce TAKEN IN EXCHANGE FOR GOODS. Wanted, a large quantity of Butter and Eggs. CHARLES GALLAGHER,

Next door to B. H. Smith, South side of the Bridge Woodstock, May 16, 1872-20

at 9.30 a. m., for St. Andrews and St. Stephen.

Up Trains connect at McAdam Junction with
Trains from St. John and Fredericton; and Down

Trains from St. John and St. St. St. St. John and St. St. St. St. John and HENRY OSBURN, Manager.

No. 13 will leave Amherst for Painsec and Trains with Trains for Boston, Portland, Bangor, St. John and Fredericton.

JOSEPH DENT,

THE Lot and Premises at Upper Woodstock, formerly occupied by T. B. Winslow, and known as the Harper property. Possession of the Dwelles of the Store on JOHN C. WINSLOW. Woodstock. May 8, 1862-19

ANCHOR LINE

Late of Little River Mills. Trans-Atlantic Steam Packet SHIPS. REGULAR AND DIRECT

Steam Communication from Glasgow, Liverpool and London to Halifax and Saint John, N. B.



THE splendid steamship "Olympia," 2,200 tons L Captain John Young, sailed from Glasgow for Agricultural Societies and Country Dealers York, loading, hence for Glasgow. This ship (so much admired on her last trip to this port) will Seed at St. John Wholesale Prices for cash. take passengers either from New York or through

The "Olympia" will be followed by the Firstlass full powered screw steamship "SIDONIAN." For Halifax and St. John, N. B. Goods taken for Prince Edward's Island, via

No bill of lading signed for a less sum than half

Drafts issued by this Agency for £1 and upwards payable on presentation. Cabin Passage, Intermediate do... Steerage do., For freight or other information apply in Glasgow supplies must not exceed 450 lbs. for any one emi- to Messrs. Handyside & Henderson, 51 Union street; apply in London to Messrs. Stewart, Martin wherever found; it should be cherished Route will be in a condition to admit of the tranor to Messrs. T. C. Jones of Co., 26 Chapel street; apply in Halifax to Messrs. Thomas A. S. DeWolf

of Son, 141 Upper Water street, or here to SCAMMELL BROS., Agents, 5 and 6 Smyth street, Remember the place. st john june 13 Woodstock, April 19, 1872 .- tf-16

customers that he has moved his Stock of Goods into his New Brick Store, Connell Street, HIS EXCELLENCY THE GOVERNOR GENE-RAL IN COUNCIL. JOHN C. COLE. ON the recommendation of the Honorable the Minister of Customs, and in parsuance of the provisions of the 8th Section of the Act 31st Vic., Cap. 6, intituled: "An Act respecting the Customs," His Excellency in Council has been pleased to order, and it is hereby ordered, that Silver Islet, Lake Superior, be and the same is hereby constituted and erected into an Out Port of Customs ander the survey of the Port of Sault Ste. Marie. WM. H. LEE,

CUSTOMS DEPARTMENT. Ottawa, 6th June, 1872. ing date the 3rd instant, and under the authority vested in him, by the 3rd Section of the 34th Victoria Cap 10, has been pleased to order and direct that the following articles be transferred to the list of goods which may be imported into Canada, free of duty, viz: " Precipitate of Copper."

Analine Salts used for dveing purposes." By Command. R, S. M. BOUCHETTE, SEEDS!

Notice of Removal!

MHE undersigned desires to notify his friends and

Notice.

opposite "American House."

Woodstock, May 7, 1871-tf-19

SEEDS FRESH

GARDEN,

FIELD, And FLOWER SEEDS.

AT SMITH'S DRUG SHOP, Main Street, Woodstock. May 3, 1872.



Now Ready for Sale

Small & Fisher Bro.'s A GOOD ASSORTMENT OF

Agricultural Implements good Machine will last for years, and cannot help paying for itself ten times over. Call at once and call soon or they will be all gone. These Machines HUSSY PLOWS, No. 6 and 8; ing in old factory's or stores for years, but are right IRONBEAM PLOWS, No. 35, 36 & 37 from the factory newly made, with all the lates

CULTIVATORS, FARM WAGONS;

THRESHING MACHINES and HORSE POWERS STOVES OF ALL KINDS. Mill Work and General Foundry Work done to order Sales' Room, Main Street. Foundry, near the Free School Building.

YOU WILL FIND AT The undermentioned article which are just open

Dry Goods. CROCKERYWARE.

Almost an endless variety of Dishes, China Setts, as some of the most celebrated trotting horses in Stone Setts, Glassware in great variety, Lustre the world-Setts, Molasses Dishes, Goblets, Tumblers, Glass
Plates, Wine Glasses, &c.; Flower Pots, Toilet
Setts, Stone Jugs, Cream Jars, Milk Pans, Butter
Jars, Spittoons, Teapots—to kill—if one wont buy

Pedigree—John Bright was sired by "Nero," he by "Jehu," he by "Warrior," he by "Bush Messenger," whose grand sire was the old imported Messenger.

Print's dam was "Smith Mare" sired by "Pedigree—John Bright was sired by "Nero," he by "Jehu," he by "Warrior," he by "Bush Messenger."

Call and see our GROCERIES. Flour, Pork, Molasses. Tea, Chocolate, Sugar, Rice, Barley, Soda Biscuit, Graham, Sweet, Pilot; by "Morgan Empire," he by "Green Mountain 2nd," he by "Gifford," he by "Woodbury," he Oat Meal, Corn Meal, Graham Flour, Buckwheat by "Justin Morgan." The dam of the "Kirk

Just Opened!

Woodstock, May 1, 1872.

ONE TON EACH

Raw, Boiled and Linseed

To arrive from Ontario, when the Blockade is raised

5 Tons Northern Canadian

Clover Seed, For Eastport, St. Andrews, Calais, Portland

FIFTY BUSHELS

Woodstock, April 5, 1872.-14

d cles, which will be sold at a low rate, and warranted to be of good quality: 20 bbls. TEA ROSE FLOUR;

10 bbls. COR. V. ME.AL.

Molasses, Tea, Parafine, Spices, Tobacco, Ci-

gars, Rice, Biscuit, Nuts, Dried Apples, Con- wick Currency at St. John. fectionery, Fish, &c., &c. I will keep a good Chairs and Bedsteads. I invite every one to give me a call, as I intend keeping nothing but good articles. Shop next to the well-known Store occupied by E. J. Smith, Esq., South side of the bridge. FRANK W. BOURNE.

Government House, Ottawa, Tuesday, 11th day of June, 1872.

LL persons indebted to the Estate of the late Alexander McTavish, are requested to make immediate payment at British House, otherwise their Accounts will be placed in the hands of an Attorney for collection.

Clerk Privy Council ALBION HOUSE.

McGill and St. Paul Sts. MONTREAL, CANADA. AS, for twenty years, been the favorite resort I of the general travelling Public in the United States, as well as in Canada, when visiting Montreal on business or pleasure. It is centrally located on McGill street, the great thoroughfare and commercial centre of the city, commanding a nagnificent view of the River St. Lawrence, the Victoria Bridge on the left, and a full view of Victoria Square and Mount Royal on the right. The Hotel is furnished throughout in a superior nanner, and everything arranged with a view to the comfort of guests. As one of the largest hotels in the Dominion aving ample accomodation for 500 guests, while kept in first-class style, the moderate snm of \$1.50 will be charged as heretofore. The travelling community will consult their own nterests by remembering the Albion Hotel, when

DECKER, STEARNS & CUNERAY. LAND FOR SALE. 100 A CRES, Parish Kent, known as Lot 59. Moose Mountain; 100 Acres Parish Kent, on the Eastern side Glassville road, near "Farley Mills," so called; 88 acres, Parish Kent, known as the "Dowling" Lot; 100 acres, Parish South New Burgh, known as the "Main" Lot; 100 acres, Parish South New Burgh, known as Lot 5; 135 acres, Parish Williamstown Settlement, South of John Keif's-this property crosses the main road. For terms apply to JOHN C. WINSLOW.

Woodstock, April 23, 1872

ARMS' ENERSED VED!

Price \$28.00. NOTHER new lot of those nice "Arms'" and A Raymond's Improved "Singer"

SEWING MACHINES. Spring has come, and with it a large amount of Sewing to be done in every house, but with one of prised to find how easy and well it can be done .f you intend buying, why not buy at once? A are not old, played-out things that have been lay-

Office—Next door above W. Q. Shaw's. J. G. EMERY, General Agent For the Province of New Brunswick. Woodstock, N. B., April, 12, 1872. The Trotting Stallion

"JOHN BRIGHT," TILL make the following season at his owner's Stable, in Woodstock. Terms-One service, \$10; : eason, \$15; to in sure, \$20; \$3 of which payabl at time of service, balance when mare proves with foal. John Bright will be eight years old in August next, and weighs 1,000 lbs. He is the winner of the Stallion Race in Houlton last Fall, and of the Stallion Races in Woodstock and Fredericton in 1870, making at the latter place a record of As is shown below, John Bright is a strong

bred Messenger (Warrior) with a grade of "Mor-

gan" and "Wild Air," being of the same stock, and inbred to "Messenger" in the same manner Bright's dam was "Smith Mare," sired by The dam of "Nero" was "Kirk Mare," sired



THE Tenth Volume of Wood's Household Maga-zine begins with January '72. It is edited by Gail Hamilton, S. S. Wood, and H. V. Osborne, and includes among its regular contributors, Horace Greeley, Gail Hamilton, Thos. K. Beecher, Dr. Dio Lewis, Dr. W. W. Hall, James Parton, etc.— Harriet Beecher Stowe, Brick Pomeroy, John G. Saxe. Maj. Genl. Kilpatrick, Petroleum V. Nasby, etc., write for it occasionally. Terms, One Dollar a year. In clubbing, three first-class periodicals are given for the price of one of them. The most liberal Premium List ever published. No periodical is more frequently or favorably mentioned by the press. "Wood's Household Magazine is one of the monuments of business enterprise which mark the age."—Methodist Home Journal, Philadelphia, Pa. "It has been improving ever since we knew it—a good criterion for the future."—Courier, New Market, Canada. "It is a marvel of ier, New Market, Canada. "It is a marvel of

WILL, until further notice, leave Woodstock every Wednesday and Saturday morning for St. Andrews, Calais, Eastport, Portland and Boston, and intermediate places.

Leave Boston every Monday and Thursday Leave Portland every Monday and Thursday at o'clock. p. m.

Morey and freight of every description forwarded with despatch and promptly delivered.

All freights will be collected on delivery of goods. PRINCIPAL OFFICES: 8 and 10 Court Square, Frisbie's Block, Houlton

American Consul's Office, St. Andrews. Golden Fleece, JOHN McLAUCHLAN, Woodstock, April 12, 1872.-15

H 357 200 International Steamship Co'y.

SPRING ARRANGEMENT.



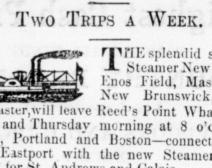

Master, will leave Reed's Point Wharf every Monday and Thursday morning at 8 o'clock, for Eastport, Portland and Boston-connecting both can be supplied with a ton or 3 tons of the above | ways at Eastport with the new Steamer "Belle Brown," for St. Andrews and Calais. Returning-Will leave Boston every Monday and Thursday morning at 8 a. m., and Portland and St. John, until further notice. Summer rates of Fare and Freight on and after A large lot of OVERCOATS and honestly, correctly, and scientifically managed April 1st, 1872.

> Calais, 2 00 Paper and Linen Fronts, Paper Collars; Portland, 4 00 Braces, Neck Ties, Gloves, Socks; By Steamer and Railway to Boston, 5 00 Caps, Rubber Overcoats, &c. FREIGHT received on Wednesdays, and Tailors' Trimmings always on hand, Saturdays up to 6 p. m. All Fares and Freight payable in New Bruns-State Rooms secured at the Company's Office, or have garments made to order should not fail can be safely granted to the insured are given by Reed's Point Wharf. All Freight must positively be paid for on Also for sale, the Improved Family Weed Dr. COLTER, Medical Examiner. delivery of Goods. No claims for allowance after Goods leave best in the Dominion; this is a Shuttle Machine, All Shipments of goods to the United States good substantial stand and a large table. Call at not already established. Applications for Agen- the Cheapest. Try us.

Certificate to prevent stoppage at Eastport.
H. W. CHISHOLM, AGENT.

St. John, N. B., May 15, 1872.

Woodstock, May 23, 1872. FOR SALE

JOHN C. WINSLOW.

INVO-THIRDS of the Valuable tract of Land on the North Branch of the Maduxnakik, now in possession of Daniel Dewett, and containing in the

whole 600 acres. Terms of payment easy.

JAMES DALY,

Executors' Notice.

WILLIAM DOHERTY, ?

Woodstock, Feb. 16, 1872. GREAT ATTRA TION

Bridges Bros., TAVE received from ENGLAND and MON-TREAL, a large Stock of Clocks, Watches,

JEWELRY,

We wish to call attention to our GOLD and SILVER WATCHES and CHAINS; having a large lot on hand, we will sell at such prices as will ensure satisfaction. Clocks of all descriptions from \$1.75 upwards.

Gold and Wedding RINGS in Great A large stock of Gold and Plated Setts o EWELRY, of the Latest and most Fashionable Our Stock of Silver and Plated ware is unusual ot; is rented for \$57.20 per year. Will be sold large, embracing Cake Baskets, Card Receivers at a bargain to close on estate. Butter Dishes, Spoon Holders, Salt Cellars, Pie Knives, Fish Knives; Table, Tea, Desert Spoons Forks, Sugar Spills, Napkin Rings, etc. etc.; all plated on genuine Albata, from the celebrated Establishment of ROGERS BRO.

Our Cuttlery department consists of Table, De sert, Tea and Fruit Knives, plated and unplated .-A good assortment of Pocket Cutlery. A nice lot of 1st Quality Sissors, all sizes. Just received from Germany, the largest lot of FLOWER VASES ever brought to Woodstock, their Salmon River Mills, or at any safe landing which we will sell at a very small advance on cost. Fredericton, Lumber of all kinds, Scantling, We have also on hand a large Stock of SMALL WARES, too numerous to mention. intending to build would do well to give us a call, Please give us a call and examine. If you do not wish to buy, you can tell your friends what you as they can be furnished with all kinds of Lumber, except Dry Lumber, which can be supplied later in

BRIDGES BROS. Watchmakers & Jewelers, Main Street, near the Bridge. Woodstock, Dec. 22, 1871.-51

SCHOOL DESKS DEBENTURES FOR SALE. EBENTURES of the Town of Woodstock amounting to two thousand dollars, in decominations ranging from one hundred to three hundred dollars each, and redeemable in from one to six years, may be obtained at the office of Town Treasurer, James Grover, Esq. Deben- Cabinet Manufacturers, tures bear interest at the rate of six per cent. per annum, payable semi-annually, on presentation of the Coupons when due. Parties having money CALL the attention of the public to their New and Improved Style of SCHOOL DESKS and to loan will find this a safe and convenient mode of investment. For further particulars apply to SEATS, such as are in use throughout the United the Town Treasurer.

GRAHAM'S

Woodstock, Feb. 22, 1872. -tf-8

as can be done elsewhere, respectfully solicit a call. They have also on hand a general assort-PAIN ERADICATOR The remarkable success that has attended this preparation has established its superiority over all others for the following complaints: Rheumatism, Neuralgia, Spinal Com-plaints, Pains in the Chest, Side and Back, Sore Breasts, Abscess, Sores, Erysipelas, Salt Rheum, Wounds, Bruises, Burns, Sprains, Scalds, Frost Bites, Hives, Influenza, Diptheria, Asthma, Pathisic, Coughs, Cotds, Earache, Headache. The following testimonial from Cornwallis, N.S., where it was first prepared, will recommend it to

We the undersigned residents of Cornwallis, having observed the astonishing effects resulting from the use of Graham's Pain Eradicator, and having used it ourselves and in our families with the best success for the removal of complaints for which it is intended, confidently recommend it to the public as surpassing any Liniment or Pain Killer in use. William Murray, Presbyterian Minister, Cun-JAMES PARKER, Baptist Minister, Billtown.

JAMES C. HENNIGAR, Wesleyan Minister, Can-DAVID FREEMAN, Baptist Minister, Canning. JOHN R. KEAN, Congregationalist Minister, Can-JOHN READ, Wesleyan Minister, Berwick. The balance of the list, containing the names of nany Magistrates and other influential gentlemen f the place, is omitted for want of space.

T. GRAHAM & SON Flour! Flour!

MEAL! MEAL!

Price Twenty-Five Cents.

MEAL! J. C. CHAMBERLAIN, Esq.,—SIR,—This is to certify that my wife was very low with Lung Disease. The Doctor had given her up. He said her lungs were tuberculed and medicine could form her former customers, and the public, that RAISINS! RAISINS!

NEW FRUIT. Fruit Preserving Jars! TEAS! SUGARS!

Tobaccos, ALL KINDS OF

Corner of Main and Queen Streets. Woodstock, August 4, 1871.-31

1871. September 20, 1871.



FIRST ARRIVAL AT DOMINION HALL!

UST opened at the above establishment, the largest and best selected stock of Cloths in this market, consisting in part of :-Blue and Black Beaver; do. Trico, Blue and Black Broads; English, Scotch and Canadian Tweeds, in great variety. All of which will be made up to order in a world.

That it is the most secure company is proven and Painted. Parlor Suits, in Hair after noon Train arrives from Boston, for Eastport All of which will be made up to order in a world.

> Cutting done at Short Notice. to call before purchasing elsewhere. SEWING MACHINE, the cheapest and making the stitch alike on both sides, with a

REEFERS, sold cheap.

amounts over \$100 must have a U. S. Consul's Drug Store. Woodstock, Sep. 21, 1871.

Foster & Son's

STANDARD Nail, Shoe Nail & Tack Executors. Works.



OFFICE AND DEPOT Nos. 9 & 11 GEORGE'S STREET,

ST. JOHN, N. B.

NOTICE.

NOTICE.

JAMES TIBBITS, SON & CO.

SCHOOL DESKS!

C. COOPER & CO.,

FREDERICTON,

ment of all kinds of FURNITURE, which they

Street, Factory, George Street,

Fredericton, N. B.

CURE of BRONCHITIS.

JOHN SILVER.
Sworn before me, at Smithfield, this 6th day of

pril, A. D., 1870.

Bros., St. John.

ended to promptly.

Woodstock, April 28, 1870.

are prepared to sell at moderate rates.

October 6, 1871.-40

Salmon River Mills, March 1, 1872.-6m-9

THE undersigned hereby give notice that they Assessors for the Town of Woodstock for the current SILVER AND PLATED-WARE. year, and have been duly sworn. And they direct the attention of all rate-pavers of said Town to the 47th Section of 19 Victoria, Chapter 52.

Dated at Woodstock the 26th April, 1872. STEPHEN SMITH. JOHN McCORMAC G. W. VANWART. LAND FOR SALE.

LOT of Land on Richmond Street, near the A bank of the River, in the Town of Woodtock, known as the Connolly or Joseph Connell Enquire of either of the undersigned

JAS. GROVER, SIDNEY, NEAR UNION ST., Woodstock, Dec. 12, 1871-tf-50 ST. JOHN, N. B.

THE undersigned will be prepared to deliver, on L. H. YOUNG. and after the Opening of Navigation, from J. BERRYMAN, M. D.,

> PLOUGH BOLTS. SQUARE HEAD BOLTS, LAG SCREWS, &C. Machine Forged and Hot Pressed Nuts, Made with the most approved Machinery, and Iron best stock. None but FIRST CLASS WORK

P. O. Box 132, St. John, N. B Insolvent Act of 1869. James Logan and Matthew Lindsay, Plaintifs, and Daniel McLean, Defendant. A WRIT of Attachment has issued in this cause. A Woodstock, April 4th, 1872. F. R. J. DIBBLEE,

SEATS, such as are in use throughout the States and in the Training and Model Schools, Fredericton, (where samples of their work can be Prescribed by the Board of Education of NEW BRUNSWICK.

ST. JOHN, N. B.,

SHERIFFS' SALE.

J. M. WELLINGTON, J. P. Wonderful Cure of Lung Disease. BEOOKLIN, April 5th, 1870. J. C. CHAMBERLAIN, Esq., -SIR, -This is to not help her. As a last resort, I purchased a bottle she has added to her previous class of goods, of the Great Shoshonees Remedy, At the expir-

William Connell.

You may may publish the facts for the benefit of those similarly afflicted. GOODS in variety. Also, T. C. BROWN, Episcopal Methodist Minister. Price of Remedy in large Pint Bottles \$1.00 Pills per Box 25 cents. For Sale in Woodstock by Dr. Smith Wholesale Agents for New Brunswick,

"Golden Fleece," TAILORING ESTABLISHMENT Campaign of 1870,

HAVING procured the services of Mr. J. Through Tickets to nearly all points in CANADA and the West. Fares lower than by any other A FIRST - CLASS WORKMAN. We are now prepared to execute all orders in this Department in the Latest Styles, according to instructions and up to time. Customers wanting Garments Cut, will be at-

M. McGUIRK,

Proprietor

NATIONAL LIFE INSURANCE CO., OF THE UNITED STATES OF AMERICA Washington, D. C. CASH CAPITAL, \$1,000.000.

A New Cutter and No Surrender!

Approved July 25, 1868. OFFICERS. Clarence H. Clark, Philadelphia, President.

Jay Cooke, Chairman Finance and Executive Committee.

Chartered by special Act or

Congress.

Henry D. Cooke, Washington, Vice Presidents E. A. Rollins, Philadelphia, Emerson W. Peet, Phila., Secretary & Actuary. That the National Life Insurance Company of the United States of America is the most popular company in this country is evinced by the fact that in the first twenty months of its existence it received about 12,000 APPLICATIONS and issued 10,000 POLICIES, a much larger number than was ever issued at the same period of its existence by any other life Insurance Company in the

by its Capital of \$1,000,000. That it is is guaranteed by the character and skill of its owners and managers, who, in addition to their rors, Spring Beds, Matresses, Window Shades, &c. integrity and ability, are influenced by pecaniary interests. Its rates of premium are as low as is consistent with entire safety. Its plan is attirely free from any complications gf notes, interest, Chromos & Engravings, always on hand dividends, &c. Its contracts are definite, clear, and impossible to be misunderstood or missepre. sented. Its policies contain all of the promises made by the company, and are exceedingly lib-Parties wishing to purchase Furnishing Goods, eral. All the advantages and privileges which this deservedly popular and strong company.

Agent for Woodstock and Vicinity. must be accompanied with Invoice, and all DOMINION HALL, opposite H. R. Baird's cies, Insurance, or for information regarding the YOUNG BROTHERS, Calais, Maine. company may be addressed to J. C. RISTEEN, General Agent, P. O. Box 428, St. John, N. B.

FARM FOR SALE. THAT pleasantly situated lot of Land fronting on the River St. John, in the Parish of Simonds,

known as the late residence of Philip D. Drier, deceased, and containing one hundred and fifty acres. There is a new Dwelling House and two large barns, about eighty acres cleared and well fenced in a credible community, with good privileges.

Also, the farm where the subscriber now resides, fronting on the said river, and containing two nundred acres, with extensive improvements. dwel ling house and outbuildings, three large barns .-Also, farming utensils and stock. All of which will be sold at a bargain to purchaser, as I am determined to sell. Possession given immediately. W. L. DRIER.

Genuine Medicines!

HE GREAT benefit received by a large portion of the community, who for years past have used the following preparations, has induced the subscriber to bring them more generally under the notice of the public, viz.: Cure All Liniment, French Ointment, for Itch, &c., Balsam of Horehound, Carleton Condition Powders, Baird's Anti-Bilious Pills, Hendrick's Mixture, -- diarrhaa, Cholera Preventative or Cramp and Pain Killer. Dyspepsia Bitters, Leeming's Essence, Blood Root Bitters. Those only Genuine which bear the stamp of the subscriber, name, or seal, on the bottle or package. By the gross or dozen at usual rates of

W. T. BAIRD, Chemist & Druggist.

Corner of King and Main Streets.

Woodstock, Feb. 2, 1872. ASSESSORS' NOTICE.

LL persons liable to pay taxes in the Parish A of Woodstock for the year 1872, are hereby notified to hand to either of the undersigned a statement of Real and Personal Estate and Income, according to law.

JAMES GROVER, R. B. KETCHUM, Assessors. J. D. KETCHUM.

Woodstock, Feb. 15, 1872 .- 6 NEW BRUNSWICK

along the River St. John, between this place and CARRIAGE and TIRE BOLTS, SLEIGH and SLED SHOE BOLTS, Boards, Shingles, Clapboards, Laths, &c. Persons

BOLT WORKS,"

Sheriff of Carleton County.

Ware-Rooms, Coy's Block, Queen Booksellers, Stationers, &c., &c., DESPECTFULLY inform their customers and the public that they have in stock the fo'lowing: Collier's History of Rome, Collier's History of Greece, Bryce's First and Second Latin Books, Bryce's First and Second Greek Book, Collins' Illustrated Dictionary, Collins' Library Dictionary, Mulholland's Elementary Arithmetic, Langster's National Arithmetic, Eaton & Frazee's Book-Keeping and Blanks for ditto, Todhunter's Algebra for beginners. Chamber's Plane Geometry, Payson

To be sold at Public Auction in the Town of Woodstock. County of Carleton, in front of J. C. CHAMBERLAIN, Esq.—This is to certify the Sheriff's Office, on Monday, the ninth day that about three years ago I became afflicted with of September next, between the hours of 12 Bronchitis, which lasted about eighteen months.— o'clock noon and 5 o'clock in the afternoon:—All I was so afflicted for the want of breath that it was the right, title, interest, claim and demand of very difficult for me to speak, and in the night time Stephen McMullin, - of, in, to or out of, all frequently throwing the clothes off and raising in that tract of land situate in the Parish of Brightthe bed to keep from strangling. I tried three of the most eminent physicians in the County of Northumberland for about a year without receiving the Wakefield grant, containing six hundred any benefit. In fact I continued getting worse all the time. At last I was advised to try the Great of the River St. John, granted to one Lawrence Shoshonees Remedy. I bought a bottle and took it, and when it was about finished I began to feel a Wiley, in the grant to William Turner and others, ittle better. I continued to use it until I had taken together with all buildings and improvements little better. I continued to use it until I had taken three bottles, when, to my satisfaction, I found that I was as well as ever I had been previous to my against the said Stephen McMullin, in favor of

> REMOVAL! THE subscriber having removed to the commo-

PROOFS; COTTONS, FLANNELS; WOOLLEN GROCERIES OF ALL KINDS, Sugar, Molasses, Teas, Raisins, Currants, &c. Her expenses being light, she is able to offer all at lowest market rates, and Cash or Country

Woodstock, Dec. 14, 1871 GRAND TRUNK RAILWAY

THE undersigned having been appointed TICKET AGENT, at Woodstock, for the GRAND TRUNK RAILWAY, is prepared to seil

Station Agent N. B. & C. Railway. Woodstock, Nov. 17, 1871.-tf 46 GRAND TRUNK RAILWAY OF CANADA.

arriving at Pointe Levi at 4.50 P. M. Leaves Pointe Levi at 9 A. M. Arriving at Riviere du Loup at in time to connect with the Mail Stage for New Brunswick. Mixed Trains for Freight and Passengers

leave Riviere du Loup on Mondays,

Wednesdays and Fridays, at

Arriving at Pointe Levi at

Arriving at Riviere du Loup at C. J. BRYDGES. Managing Director. January 10, 1870-3

HAVING ENLARGED THEIR FURNITUE WAREROOMS

Cloth, Terry and Challies. Sideboards, Etageres, Whatnots, Brackets, Mir-Children's Sleighs, Carriages and Sleds. A Choice lot of Foreign and American

very Cheap. Cabinet Making. Repairing and Upholstering by Competent Workmen. Coffins and Caskets. always on hand, and Trimmed in the neatest manner, at reasonable rates. Agents for Fisk's Patent Metalic Burial Cases. We Guarantee Satis-

Picture Frames, in Newest Styles.

Goods delivered in St. Stephen duty paid, when desired. May 26, 1870.-22

Screw Bolt and Nut Works,

PROPRIETORS.

J. & A. McMILLAN,

for beginners, Chamber's Plane Geometry, Payson, Dunton & Scribner's Copy Books, Staples' Copy Books, McMillan's Map of New Brunswick.

Calkins' Geography, Robertson's Grammar, Canadian School Song Book, Manning's Spelling Book, and the other Books of the prescribed series are daily expected. A full supply of the Entire Series, together with all School requisites, will be kept constantly on hand. kept constantly on hand. St. John, Jan. 19.

F. R. J. DIBBLEE, Sheriff. Sheriff's Office, Woodstock, January 8th 1872. } -2

ation of two days, her symptoms were decidedly by the time she had taken one bottle she was able to sit up.. By the continuance of the remedy she ROMAN SHAWLS, Latest Styles of WATER-

Produce taken in exchange.

M. McCAFFERTY. T. B. Barker & Sons, and Hannington

THROUGH TICKETS

WM. GIBSON,

MAIL TRAIN for QUEBEC and all places West, leaves Riviere du Loup daily, (Sundays excepted) at 10 A. M.

Leaves Pointe Levi on Tuesdays, Thursdays

RETURNING:

YOUNG BROTHERS, and made great additions to their stock, have now the largest and best assortment of

FURNITURE

ON THE RIVER.

Agents desired throughout the Province, where faction in all Cases, and will sell Cheap as

Simonds, April 12, 8872.-3m-15